

FIG. 1

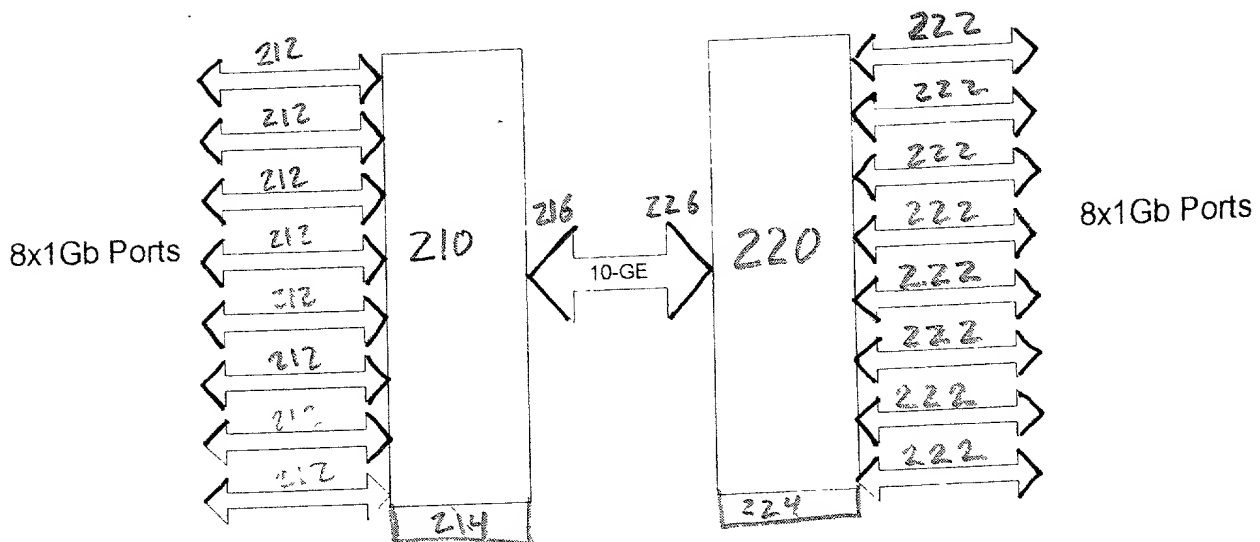

FIG. 2

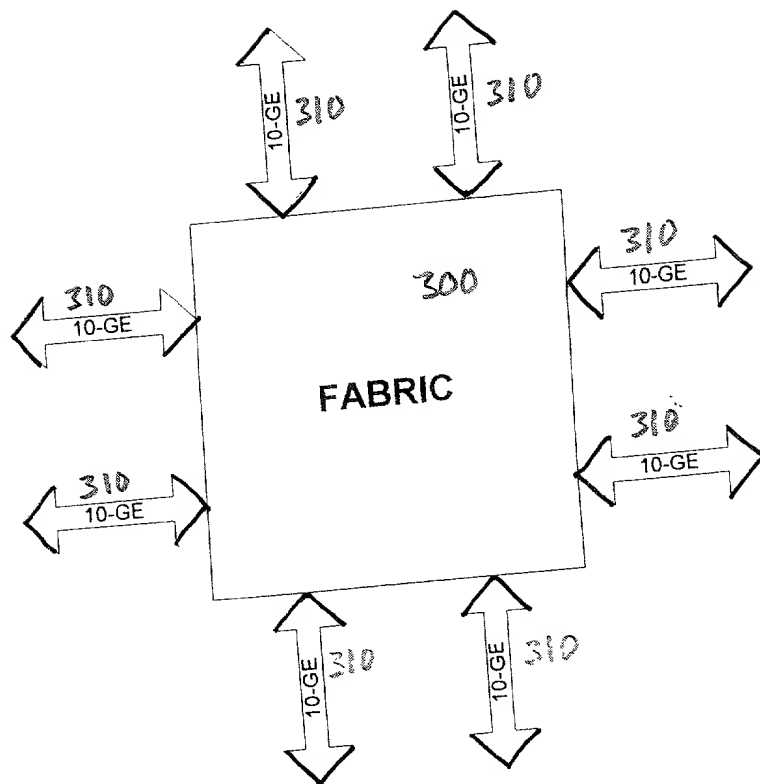

FIG. 3

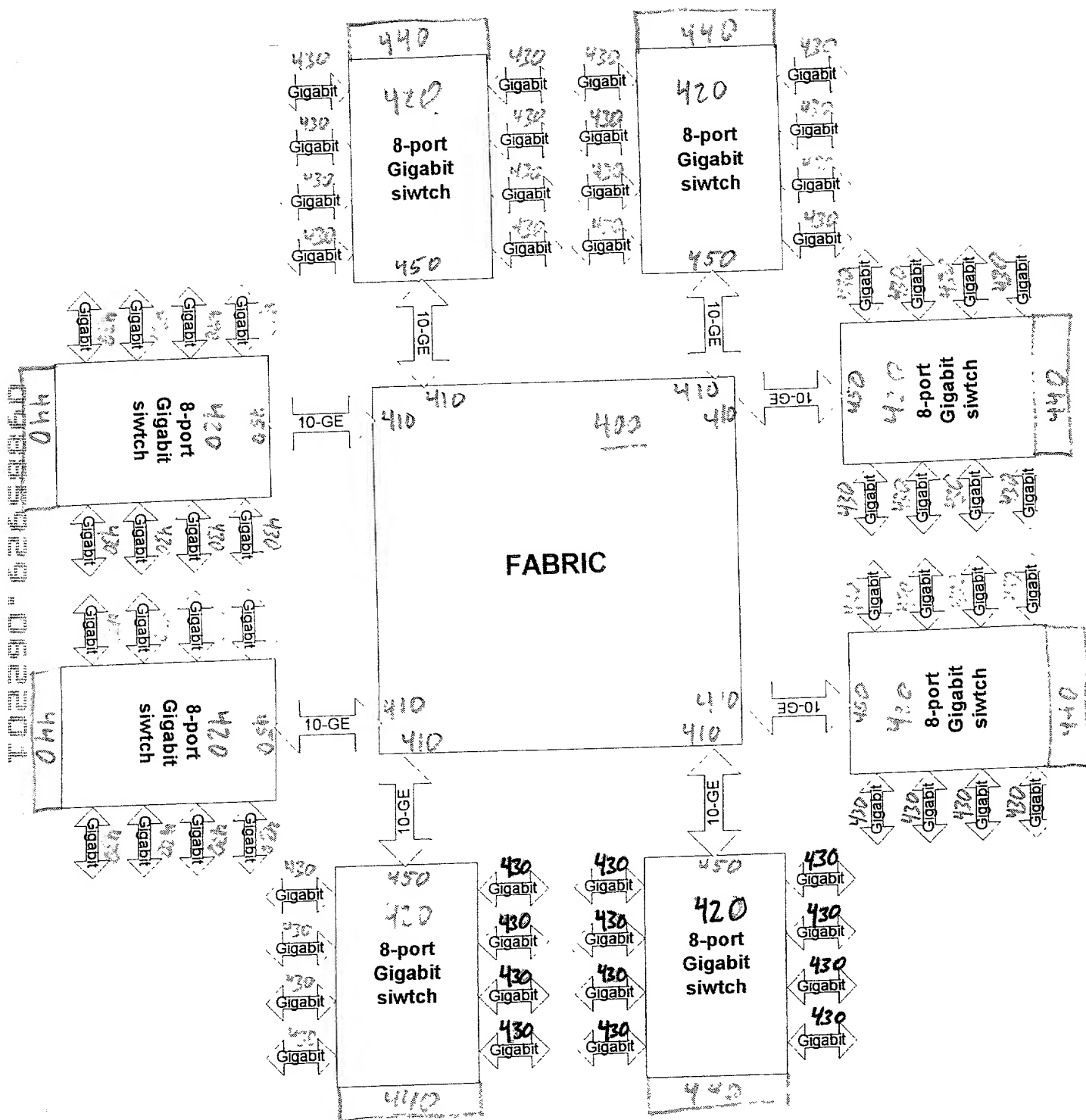

FIG. 4

General Information		Demographics		Clinical History		Physical Examination		Laboratory Studies		Imaging Studies		Treatment		Outcome			
Item	Value	Item	Value	Item	Value	Item	Value	Item	Value	Item	Value	Item	Value	Item	Value		
Age	45	Sex	Male	Chief Complaint	Headache	Location	Frontal	Duration	10 min	Frequency	3 times/week	Severity	7/10	Associated Symptoms	Nausea	Yes	
Weight	70 kg	Height	175 cm	Medical History	Hypertension	Medication	Lisinopril	Current Medication	Lisinopril	Recent Surgery	No	Family History	Stroke	Yes	Smoking Status	Smoker	
Blood Pressure	130/80 mmHg	Heart Rate	72 bpm	Neurological Exam	Normal	Visual Exam	Normal	Motor Exam	Normal	Sensor Exam	Normal	Reflex Exam	Normal	Balance Exam	Normal	Coordination Exam	Normal
Cholesterol	200 mg/dL	Glucose	100 mg/dL	Imaging Studies	CT Scan	Normal	MRI Scan	Normal	Angiogram	Normal	Biopsy	Normal	Treatment	Acetaminophen	Outcome	Improved	
Triglycerides	150 mg/dL	Hemoglobin A1c	5.6%	Pathology	Normal	Genetics	Normal	Infectious Workup	Normal	Autoimmune Workup	Normal	Prognosis	Good	Follow-up	3 months	Notes	Headache resolved with treatment.

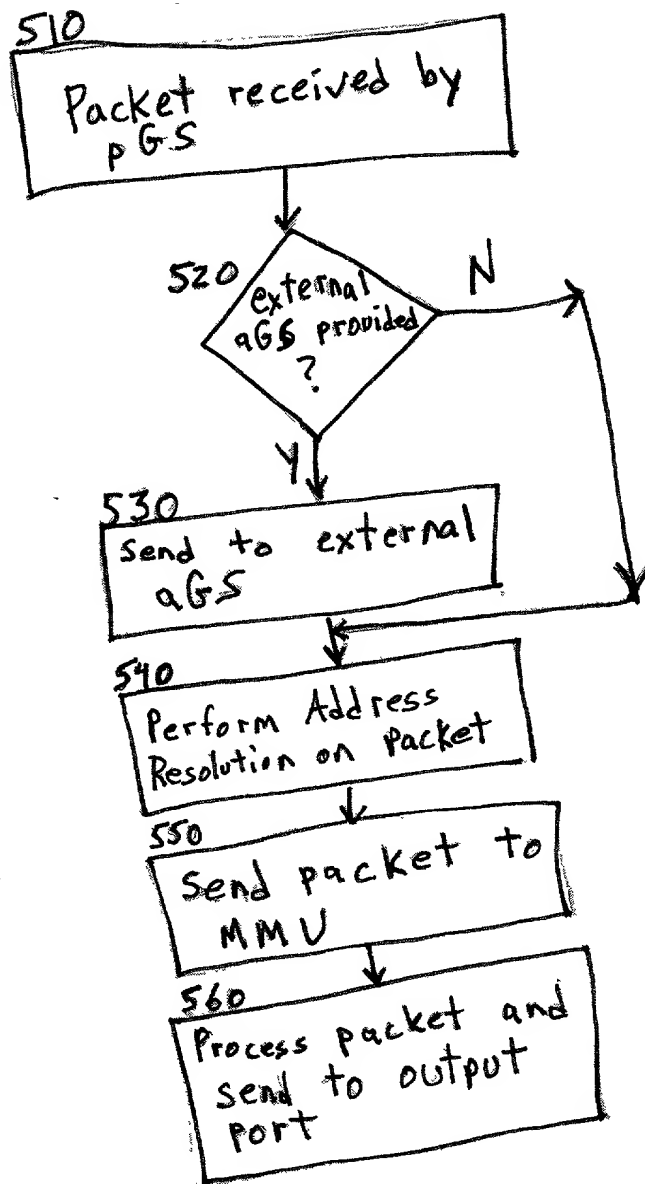

FIG. 5.